ISSN (E): 2708-2601 ISSN (P): 2708-2598

## Medical Journal of South Punjab Article DOI:10.61581/MJSP.VOL05/01/05 Volume 5, Issue 1, 2024



## Neurological complications in children with acute lymphoblastic leukemia

#### **Publication History**

Received: Jan, 20 2024 Accepted: Feb 03, 2024

024Revised: Feb 03, 2024024Published: Mar 30, 2024

#### Authors and Affiliation:

Noor-un-Nisa Masqati <sup>1\*</sup>, Zehra Fadoo <sup>2</sup>, Mir Ibrahim Sajid <sup>3</sup>, Omaima Anis Bhatti <sup>4</sup>, Areesh Bhatti

<sup>1</sup>DUHS /DIMC, Karachi, Pakistan, <sup>2,3,4,5</sup>Agha Khan University, Hospital, Karachi. \*Corresponding Author Email: n.masqati@duhs.edu.pk

## **Copyright & Licensing:**



Authors retain copyright and grant the journal right of first publication with the work simultaneously licensed under a <u>Creative</u> <u>Commons Attribution (CC-BY) 4.0</u> <u>License</u> that allows others to share the work with an acknowledgment of the work's authorship and initial publication in this journal.

#### **Conflict of Interest:**

Author(s) declared no conflict of interest.

#### Acknowledgment:

No Funding received.

**Citation:** Masqati NN, Fadoo Z, Sajid MI, Bhatti OA, Bhatti A. Neurological complications in children with acute lymphoblastic leukemia. Medical Journal of South Punjab. 2023 Mar 30; 5(1):33-40.

Please scan me to access online.



An official publication of **Medteach Private Limited, Multan, Pakistan.** Email: farman@mjsp.com.pk, Website: https://mjsp.com.pk/index.php/mjsp



Medical Journal of South Punjab Volume 5, Issue 1, 2024; pp: 33-40 Original Article



Neurological Complications in Children with Acute Lymphoblastic Leukemia

Noor-un-Nisa Masqati<sup>1\*</sup>, Zehra Fadoo<sup>2</sup>, Mir Ibrahim Sajid<sup>3</sup>, Omaima Anis Bhatti<sup>4</sup>, Areesh Bhatti

<sup>1</sup>DUHS /DIMC, Karachi, Pakistan, <sup>2,3,4,5</sup>Agha Khan University, Hospital, Karachi. \*Corresponding Author Email: n.masqati@duhs.edu.pk

#### ABSTRACT

**Objective:** To describe the frequency, clinical profile and outcome of neurological complications in children with Acute Lymphoblastic Leukemia (ALL)

**Methods:** This retrospective observational study was conducted at Agha Khan University Hospital, Karachi, Pakistan. Study included clinical record of diagnosed acute lymphoblastic leukemia children (1 year to 18 years), admitted at pediatric oncology department between October 2009 and November 2019 to identify neurological complications during chemotherapy.

**Results:** Out of 387 children with ALL, neurological events were reported in 72 (18.60%). Out of the affected patients, majority were males (n=49, 68.05%) with 44 (61%) children in between 1-10 years of age. Among these, 43 (60%) had Precursor B cell and 18 (25%) had T-cell ALL. The number of patients who developed neurological complications during induction were 29 (40%), during consolidation phase were 16 (22%) and 6 (8%) during maintenance phase of chemotherapy. Altered level of consciousness was found in 13 (18%), convulsions in 31 (43%), and motor weakness in 14 (19%). Systemic chemotherapy with high dose methotrexate 43 (60%), and L-Asparaginase 22 (31%) along with intrathecal methotrexate 41 (57%) was the most common predisposing factor. Neuropathy was found in 1 patient only. Most of the patients had gross and full recovery by hospital discharge, 7 (10%) expired and 8 (11%) had neurological deficit on hospital discharge.

**Conclusion:** Although most patients had full recovery, neurological complications are frequent during ALL therapy, and require early detection and prompt treatment to prevent permanent sequelae.

Keywords: B Cell, Children, Complications, Lymphoblastic Leukemia, Neurology

# 1. INTRODUCTION

Intensive chemotherapy in the children with treatment of acute lymphoblastic leukemia (ALL) has dramatically improved the outcome. These treatment modalities usually include vincristine, corticosteroids, methotrexate (MTX) and radiotherapy in both systemic and central nervous system (CNS) directed therapy. <sup>1</sup> In recent years, the 5 year eventfree survival of children with acute lymphoblastic leukemia (ALL) has reached 80% with the application of intensive chemotherapy protocols.<sup>1,2</sup> Despite the improved outcome in ALL, antineoplastic therapy affects both malignant cells and normal cells from mild to debilitating range and all organ systems in the acute and longterm period. The frequency of side effects has also increased. Of these side effects, acute neurological events are important, occurring in between 3% and 18.4% of children with ALL.<sup>3-6</sup> In the acute term, reported neurologic complications have included peripheral neuropathy, mostly cerebrovascular accidents, and convulsions. neurologic complications Common developing after completion of ALL treatment include leukoencephalopathy and neurocognitive defects.<sup>7-10</sup> With the increase in survival detection of these complications would be more and important. (As survival detection of rates increase, these complications grows in importance).

The objective of this study is to describe the frequency, clinical profile and neurological complications in children with acute leukemia, admitted in a tertiary care hospital of Karachi, Pakistan.

# 2. METHODOLOGY

This retrospective observational study included clinical record of diagnosed acute lymphoblastic leukemia children (1 year to 18 years) confirmed on bone marrow and peripheral blood or flow-cytometry, admitted at pediatric oncology department between October 2009 and November 2019 to identify neurological complications during chemotherapy. Ethical exemption has been obtained from the Ethics and Review Committee (ERC) of the Aga Khan University Hospital (IRB #.3429-one-ERC-14.).

Neurological complications like convulsions, headache, altered loss of consciousness, vision disturbances and ataxia were observed. This information along with baseline characteristics like age, gender, ALL phenotype, relapse cases, risk stratification, sign and symptoms at the time of presentation, phase of chemotherapy at the time of presentation and the drugs received before the presentation of neurological complications were also noted. Furthermore, laboratory investigations like complete blood (CBC), serum electrolytes, counts Prothrombin time (PT), partial prothrombin cerebrospinal (AP). and fluid time examination were recorded. The findings of electroencephalogram magnetic (EEF), resonance imaging (MRI) and computed tomography (CT) imaging were also observed where available.

Risk stratification was categorized as standard risk, high risk and very high risk. These categories are based on the NCI's Children's Oncology Groups' criteria for risk-based treatment. These are further elaborated in Table 1. The outcome of neurological complications were measured in terms of death, discharge without residual neurological complication, and discharge with residual neurological complication.

SPSS version 24 was used for the purpose of statistical analysis. Mean  $\pm$ SD was computed for quantitative variables like age and weight of the patients. Frequency and percentages were calculated for gender, immunophenotyping, risk group, relapse of disease, and neurological complications.

Inferential statistics were explored using chisquare test and independent t-test. p-value <0.05 was considered significant. Multivariable logistic regression analysis was also applied among variables found significant in univariate analysis and adjusted odds ratio was computed. Backward logistic regression method was applied to develop the final model. P-value < 0.05 was considered significant.

# 3. RESULTS

Seventy two of 387 ALL children (18.6%), mean age diagnosis  $8.9\pm4$ . years developed neurological complication. Of 72 patients who develop neurological complications 3 were CNS positive at the time of diagnosis. Patient's characteristics are shown in Table 1.

Neurological complications were significantly higher in patients with T-cell ALL phenotype (n=22, 30.1%) than that of patients with pre-B cells (n=50, 15.9%) (p-0.005). Similarly, neurological value complications were significantly higher in high risk group (n=41, 23.6%) as compared to very high risk (n=8, 22.9%) and standard risk group (n=23, 12.9%) (p-value 0.030). Moreover, neurological complications were also significantly higher in patients with relapse as compared to patients with no (p-value relapse 0.005). (Table 1) Neurological complications were higher in males as compared to females, i.e. 49 (18.8%) and 23 (18.1%) respectively (pvalue 0.861). A detailed analysis of patient demographics can be visualized in Table 2.

Among 72 patients with neurological complications, majority of events occurred during induction and consolidation phase of chemotherapy, i.e. 27 (37.5%) and 15 (20.8%) respectively. (Figure 1). Frequency of neurological symptoms among children with ALL showed convulsion 31 (43.1%), headache 28 (38.9%), vomiting 21 (29.2%),

and fever 20 (27.8%) in majority of the patients. (Figure 2).

The findings of univariate showed that the odds of neurological complications were 2.27 times significantly higher in patients with Tcells Immunophenotyping (OR: 2.27, 95% CI: 1.27-4.09) patients with high risk group (OR: 2.07, 95% CI: 1.18-3.64) and very highrisk groups (OR: 1.99, 95% CI: 0.81-4.92) and in in patients with relapse (OR: 2.97, 1.34-6.61) . However, in 95% CI: multivariate analysis, relapse was the only variable found significantly higher After adjusting for all other covariates. neurological complication was found 3.11 times higher among patients who had relapse as compared to patients without relapse (aOR 3.11, 95% CI 1.33-7.23). (Table 3).

CT and MRI findings showed that of 15 patients, in whom CT scan was performed, abnormality was found in 5 (33.3%) patients whereas of 44 patients in whom MRI was performed, abnormality was observed in 26 (59.1%) patients. An insignificant association of mortality was observed with CT scan and MRI findings. Radiological findings seen were, acute ischemic infarcts in 10 (38.5%) and findings of PRES and periventricular leukomalacia in 5 (11.4%) patients each. (Figure 3)

Majority has received methotrexate 43 (60%) and vincristine 47 (65%), followed by asparaginase 22 (31%), doxorubicin and prednisolone 16 (22%) each. Intrathecal Methotrexate 41 (57%) seems to be the most common predisposing factor.

The blood pressure reading for 54 patients were found, out of which 3 (5%) were hypertensive. The electrolyte panel showed hyponatremia in 15 (24%) out of 63 patients with recorded sodium levels, and 30 (57%) out of 52 patients with recorded calcium levels had hypocalcemia.

During the inpatient stay, 15 (21%) patients had to be admitted to the intensive care unit

for careful monitoring. Most (57, 79%) of the patients recovered from the complication and were discharged in a stable condition. Those needing PICU admission 7 (12%) required ventilator support. Eight (11%) patients were alive with residual symptoms. Loss of vision occurred in 2 patients, lower limb paraplegia and abducens nerve weakness was seen in one patient each. A small portion of the patients couldn't recover from the neurological complications 8 (11%) and about 7 (10%) of the patients expired during the inpatient treatment course.

Of 7 patients expired, 3 (42.8%) patients suffered massive intra cranial bleeding as showed by their scans, 1 (14.3%) patient had severe thrombocytopenia, while 2 (28.6%) patients were found to have cerebral sinus thrombosis at the time of death.

## Table1:

**Risk-categorization of ALL Patients** 

Risk	Description			
Category				
Standard	<ul> <li>The WBC count is less than 50,000 cells/mm3 (50.0 x 109 cells/L).</li> <li>The child is 1to 10 years old.</li> <li>There are favorable genetics (the child has chromosome and gene abnormalities linked with a favorable prognosis).</li> <li>There are no unfavorable genetics (the child has no chromosome or gene abnormalities linked with an unfavorable prognosis).</li> <li>There are no blasts in the brain or spinal cord (called the central nervous system, or CNS) and the leukemia hasn't spread to the testicles.</li> <li>The day 29 bone marrow minimal residual disease (MRD) is less than 0.01%.</li> </ul>			
High	<ul> <li>The WBC count is greater than 50,000 cells/mm3 (50.0 x 109 cells/L).</li> <li>child is 10 years or older but younger than 13 years.</li> <li>The day 29 bone marrow MRD is greater than or equal to 0.01%.</li> <li>The leukemia has spread to the testicles.</li> </ul>			
Very High The	<ul> <li>The child is older than 13 years.</li> <li>There are unfavorable genetics.</li> <li>The day 29 bone marrow MRD is greater than or equal to 0.01% and one of the following: <ul> <li>There are no favorable genetics.</li> <li>The WBC count is greater than 50,000 cells/mm3 (50.0 x 109 cells/L).</li> <li>The child is older than 9 years.</li> </ul> </li> </ul>			

<b>Table 2: Patient's</b>	characteristics
---------------------------	-----------------

	Standard Risk	High Risk	Very High
No. of patients, n (%)	178 (46)	174(45)	35 (9)
Diag	nosis on Immun	ophenotyping, 1	n (%)
Pre-B ALL	175 (98.3)	117 (67.2)	22 (62.9)
B-ALL	-	-	-
Pre-T ALL	-	5 (2.9)	1 (2.9)
T-ALL	3 (1.7)	52 (29.9)	12 (34.3)
Mean age at diagnosis, Years	5.74±2.1	11.15±3.5	13.16±2.9
	Gen	der	
Male, n (%)	113 (63.5)	123 (70.7)	24 (68.6)
Female, n (%)	65 (36.5)	51 (29.3)	11 (31.4)
Disease Relapse, n (%)	11 (6.2)	10 (5.7)	8 (22.9)
No. of patients observed neurological complication, n (%)	23 (12.9)	41 (23.6)	8 (22.9)

#### Table 3:

# Regression analysis of patients associated with neurological complication

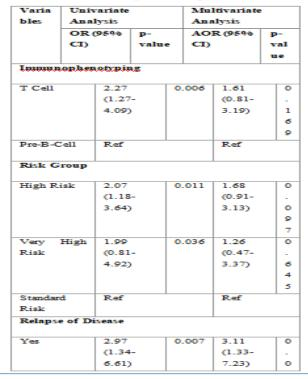

Figure 1: Phase of chemotherapy at the time of neurological complications

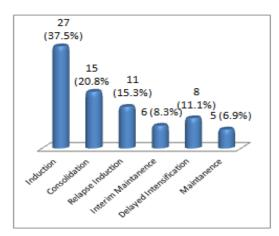

Figure 2: Frequency of Neurological Symptoms among children with acute lymphoblastic leukemia

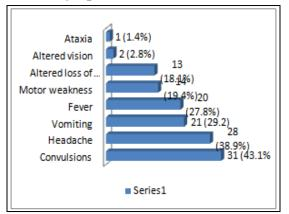

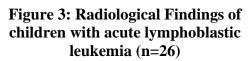

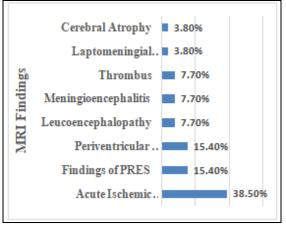

# 4. **DISCUSSION**

The neurological complications in ALL patients can either be an acute presentation or long term sequelae of the chemotherapy. In a previous study, Aytac et al recorded 40 out of 265 patients with neurological findings, out which 57.5% underwent cranial radiotherapy, 42.5% belonged to the higher risk group, and 17.5% had relapse.<sup>5</sup> However, in our findings, majority of the patients were not in relapse (61, 17%). Acutely presenting symptoms included walking disabilities, neurogenic bladder, dysarthric speech, jaw pain and meningitis. In the long term, generalized convulsions, hearing and speech disorders with mental and motor retardation were seen. Out of all the complications, the most commonly occurring during treatment were neuropathy, convulsions and meningitis.<sup>11</sup>

Parasole et al. analyzed ALL patients who were treated at their institute in a nine vear period, and 27 out of 253 patients suffered neurological complications.<sup>6</sup> The presentations included eye deviation, tonicclonic seizures, hallucinations, speech and motor disturbances. About 70.4% of the cases resolved quickly, both spontaneously also with administrations and of benzodiazepines or barbiturates, and 29.6% of the patients were admitted in the intensive care unit.<sup>6</sup> Similarly, in our patient cohort, 21% of patients were admitted in the Paediatric Intensive Care Unit (PICU), however, most of them recovered rapidly without medical intervention. In 18 (67%) of patients, the electroencephalography was abnormal, showing slow rhythm of cerebral activity and focal abnormal spikes in various brain lobes, with and without ischemic changes and pathological MRI scans were observed in 18 (52%) of our patients.

Acute ischemic infarct was the most frequent neurological complication found in our study, followed by Posterior Reversible

Encephalopathy Syndrome (PRES). This syndrome comprises of a combination of headache, seizures, altered mental status and visual disturbances.<sup>12</sup> On neuroimaging, predominantly transient posterior bilateral lesions in cerebral white matter are found. This condition has been linked to cancers, hypertension, eclampsia, renal disorders and autoimmune diseases. The cortical and subcortical regions of occipital and parietal lobes are more commonly involved. The exact mechanism of disease is unknown, but it has been hypothesized that high blood pressure causes endothelial damage in the blood brain barrier, leading to capillary hyper perfusion and consequent vasogenic edema.

Acute lymphoblastic leukemia in children is fundamentally managed with CNS directed therapy. Mainly white matter destruction, vascular damage leading to hemorrhage and calcification and enlargement of ventricles or sulci as a sign of cortical atrophy has been reported due to this kind of therapy.<sup>5</sup> The major chemotherapeutic agent found to be the cause of acute, sub-acute and chronic neurological complication is methotrexate, which is a folate-antagonist.

In order to prevent relapses in bone marrow, testicles and CNS, an intensive chemotherapy schedule is administered to ALL patients. Prior to this, a precise risk assessment is required for a successful treatment, which includes assessing the status of the CNS at the time of diagnosis. According to current protocols, a CNS directed therapy is adopted in which initial CNS assessment decides whether a single IT MTX should be given, or in case of the CNS being affected, lumbar puncture may be done MTX and a triple IT therapy is administered.13

Asparaginase has shown to be an integral part of ALL therapy, given that optimum dose of Asparaginase can significantly improve outcomes in the patients. Thus, clinicians managing children with ALL and a therapy - associated thrombosis are faced with a significant dilemma i.e. should they reexpose the patient to Asparaginase with the attendant risk of recurrent thrombosis or omit Asparaginase from therapy and thereby increase the risk of relapse. Qureshi et al. showed that optimal Asparagine depletion is central to the success of modern regimes for treatment of ALL, however predisposing to a significant risk of thrombosis. Nevertheless, their study demonstrates that re-exposure to Asparaginase is feasible and safe for the patient.<sup>14</sup>

# 5. CONCLUSION

Although most patients had full recovery, neurological complications are frequent during ALL therapy, and require early detection and prompt treatment to prevent permanent sequelae.

# REFERENCES

- 1. Schrappe M, Nachman J, Hunger S. Educational symposium on long-term results of large prospective clinical trials for childhood acute lymphoblastic leukemia (1985-2000). Leukemia. 2010;24: 253-254.
- 2. Günes, AM, Oren H, Baytan B. The long-term results of childhood acute lymphoblastic leukemia at two centers from Turkey: 15 years of experience with the ALL-BFM 95 protocol. Ann Hematol. 2014;93:1677-1684.
- 3. Ray M, Marwaha RK, Trehan A. Chemotherapy related fatal neurotoxicity during induction in acute lymphoblastic leukemia. Indian J Pediatr. 2002;69:185-187.
- 4. Kuskonmaz B, Unal S, Gumruk F, Cetin M, Tuncer AM, Gurgey A. The neurologic complications in pediatric acute lymphoblastic leukemia patients excluding leukemic

infiltration. Leuk Res. 2006; 30:537-541.

- Aytaç S, Yetgin S, Tavil B. Acute and long-term neurologic complications in children with acute lymphoblastic leukemia. Turk J Pediatr. 2006;48:1-7.
- 6. Parasole R, Petruzziello F, Menna G. Central nervous system complications during treatment of acute lymphoblastic leukemia in a single pediatric institution. Leuk Lymphoma. 2010;51:1063-1071.
- Rahman AA MM, Sadeque S. Acute and long-term neurological complications in children with acute lymphoblastic leukemia.
   Bangladesh Med Res Counc Bull. 2008;34(3):90-3.
- 8. Ranta S TR, Mäkipernaa A, Albertsen BK, Frisk T, Tedgård U, Jónsson OG et al. Cerebral sinus venous thromboses in children with acute lymphoblastic leukaemia–a multicentre study from the Nordic Society of Paediatric Haematology and Oncology. Br J Haematol 2015;168(4):547-52.
- 9. Duarte X ES, Neto AM, Pereira F. . Incidence and risk factors for Central Nervous System thrombosis in paediatric acute lymphoblastic leukaemia during intensive asparaginase treatment: a singlecentre cohort study. Br J Haematol 2016;174(2):280-91.
- 10. Millan NC PA, Guitter MR, Zubizarreta PA, Monges MS, Felice MS. Acute and sub-acute neurological toxicity in children treated for acute lymphoblastic leukemia. Leuk Res 2018;65:86-93
- 11. Baytan B EM, Güler S, Güneş AM, Okan M. . Acute central nervous system complications in pediatric

acute lymphoblastic leukemia. Pediatr Neurol. 2015;53(4):312-8.

- 12. Cordelli DM MR, Zama D, Toni F, Castelli I, Ricci E, Franzoni E et al. Central nervous system complications in children receiving chemotherapy or hematopoietic stem cell transplantation. Front Pediatr 2017;5:105.
- 13. Vagace JM dlMM, Caceres-Marzal C, de Murillo SG, Gervasini G. Central nervous system chemotoxicity during treatment of pediatric acute lymphoblastic leukemia/lymphoma. Crit Rev Oncol Hematol. 2012;84(2):274-86.
- 14. Qureshi A MC, Richards S, Vora A, Goulden N. Asparaginase-related venous thrombosis in UKALL 2003re-exposure to asparaginase is feasible and safe. Br J Haematol 2010;149(3):410-3.
- 15. Millan NC, Pastrana A, Guitter MR., Zubizarreta PA, Monges MS, Felice MS. Acute and sub-acute neurological toxicity in children treated for acute lymphoblastic leukemia. Leukemia Research. 2018;65:86-93.

16. Anastasopoulou S, Eriksson MA, Heyman M, Wang C, Niinimäki R, Mikkel S et al. Posterior reversible encephalopathy syndrome in children with acute lymphoblastic leukemia: clinical characteristics, risk factors, course, and outcome of disease. Pediatric Blood & Cancer. 2019;66(5):e27594.

17. Lin W, Xie J, Zhang J, Cheng H, Cui H, Zhang Y et al. Posterior reversible encephalopathy syndrome in children with acute lymphoblastic leukemia during remission induction chemotherapy: a single-center retrospective study. Minerva Pediatrica. 2019; 75(6):808-816.

- Baytan B, Evim MS, Güler S, Güneş AM, Okan M. Acute central nervous system complications in pediatric acute lymphoblastic leukemia. Pediatric Neurology. 2015;53(4):312-318.
- 19. Banerjee JS, Heyman M, Palomäki M, Lähteenmäki P, Arola M, Riikonen PV et al. Posterior reversible encephalopathy syndrome: risk factors and impact on the outcome in children with acute lymphoblastic leukemia treated with nordic protocols. Journal of pediatric hematology/oncology, 2018;40(1):e1 3-e18.
- 20. Rahiman EA, Rajendran A, Sankhyan N, Singh P, Muralidharan J, Bansal D et al. Acute neurological complications during acute lymphoblastic leukemia therapy: A single-center experience over 10 years. Indian Journal of Cancer, 2021;58(4):p545.
- 21. Cordelli DM, Masetti R, Zama D, Toni F, Castelli I, Ricci E. Central nervous system complications in children receiving chemotherapy or hematopoietic stem cell transplantation. Frontiers in pediatrics. 2017;5:p105.
- 22. Anastasopoulou S, Heyman M, Eriksson MA, Niinimäki R, Taskinen M, Mikkel S et al. Seizures during

treatment of childhood acute lymphoblastic leukemia: A population-based cohort study. European Journal of Paediatric Neurology. 2020;27:72-77.

- 23. Tang JH, Tian JM, Sheng M, Hu SY, Li Y et al. Study of posterior reversible encephalopathy syndrome in children with acute lymphoblastic leukemia after induction chemotherapy. Journal of Child Neurology. 2016;31(3):279-284.
- 24. Banerjee J. Niinimäki R. Lähteenmäki P, Hed Myrberg I, Arola M, Riikonen P et al. The spectrum of acute central nervous system symptoms during the treatment of childhood acute lymphoblastic leukaemia. Pediatric Blood Cancer, 20206;7(2): & e27999.